



CardioRisk Laboratories

At the Heart of Good Health

♥ DETECT
♥ ASSESS
♥ PREVENT

CARDIORISK AAA SCREENING

Patient Name: LOMBARDI, DEBORAH Date: 03-27-2025

DOB: 04/16/1955 Sex: F

Referring Provider: AMY BASS

Vascular Technician: TIFANY DOUGLAS

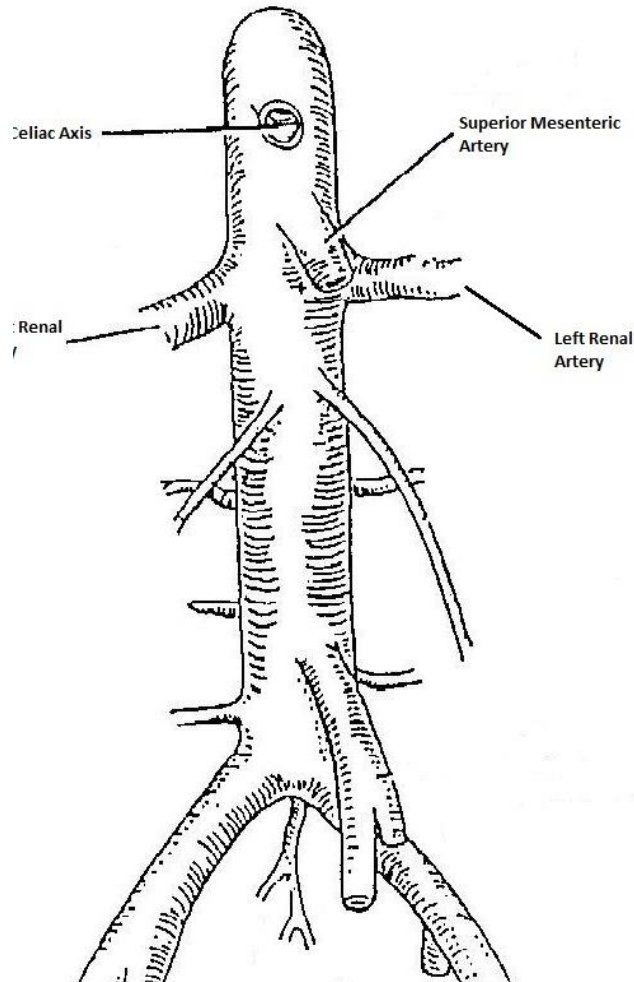

Aorta Prox

1.9 cm Trans X 1.5 cm AP

Aorta Mid

1.6 cm Trans X 1.6 cm AP

Aorta Distal

1.7 cm Trans X 1.4 cm AP

Comments: No Abdominal Aortic Dilatation / Aneurysm was identified in the submitted images. No plaque was identified in the submitted images.

Early Detection of Cardio-Vascular Disease..."before it's too late"



